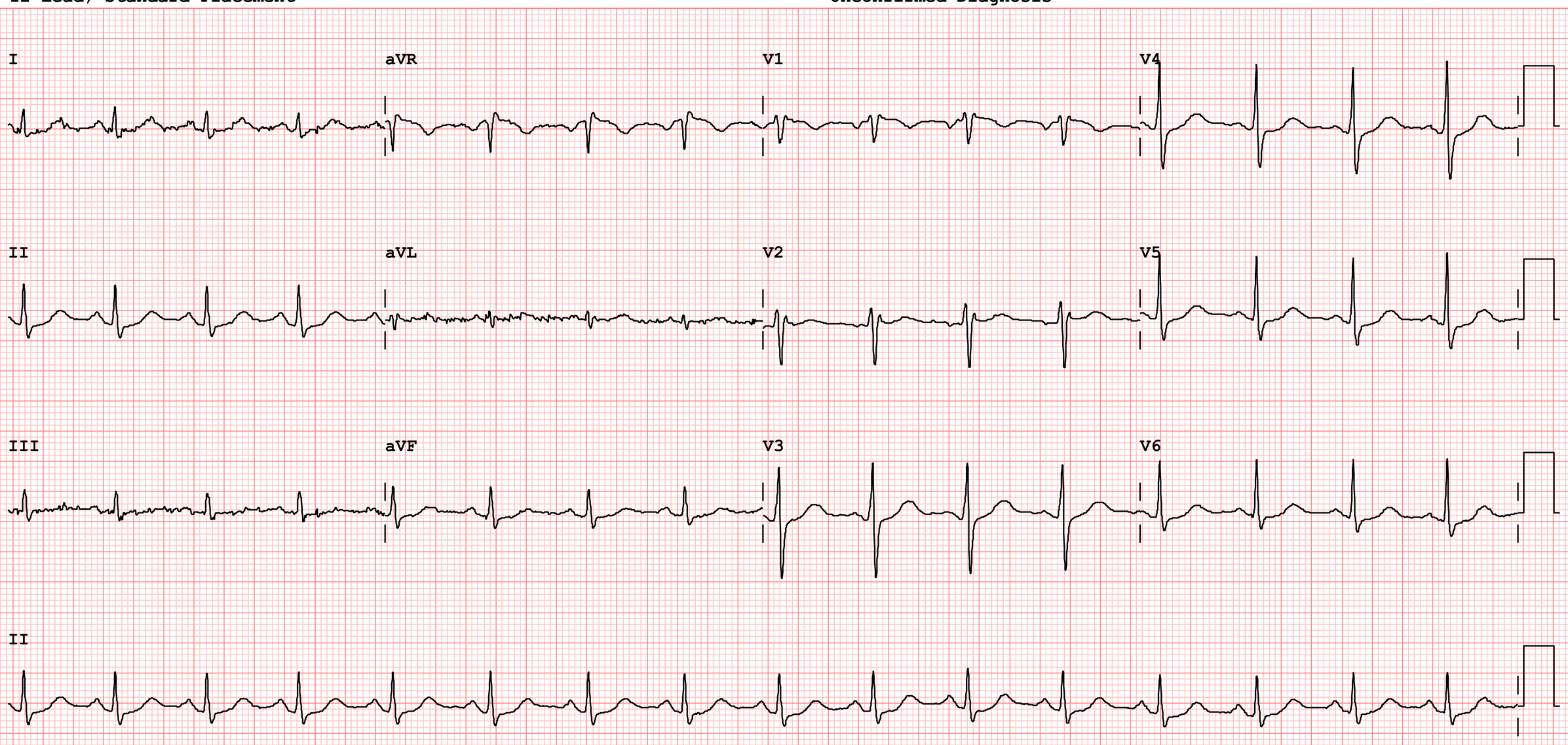
POTTI SAMPATH KUMAR 26/11/2020 10:37:59

51 Years Male SRINIVASA HEART CENTRE,HNK,WGL.

Rate	96	. SINUS RHYTHM	normal P axis, V-rate 50- 99
RR	625	. PROBABLE LEFT ATRIAL ENLARGEMENT	P >50mS, <-0.10mV V1
PR	144	. RSR' IN V1 OR V2, RIGHT VCD OR RVH	QRS area positive & R' V1/V2
QRSD	97		
QT	370		
QTcB	468		
QTcF	433		
--AXIS--			
P	44		
QRS	59		
T	37		

- BORDERLINE ECG -

12 Lead; Standard Placement Unconfirmed Diagnosis



Device: Speed: 25 mm/sec Limb: 10 mm/mV Chest: 10.0 mm/mV F 60~ 0.15-150 Hz 100B CL P?